



Uzel B, Salman FG, Darbaz B, Zerdelci S, Gurbuz BC, Baycelebi D, Karakok E, Aktepe F, Bulbul G, Turkmen I, Unlu M, Oktay M, Kocarslan S, Soylemez T, Koy Y, Bayramoglu Z, Cayir S, Tekin E, Bozaba E, Tokat F, Tangul D, Akbas T, Yusuf EM, Senocak MS, Keles GE Memorial Hospitals Group, Basaksehir Cam and Sakura City Hospital, Istanbul Medeniyet University Departments of Pathology, Istanbul, Turkey, Virasoft Corporation, NY, USA

BACKGROUND

Frozen section examination is one of the key consultation to surgeons for decision making during surgical procedures especially oncological surgeries. Besides its speed, some artifacts and quality issues such as ice freezing, shattering, overstaining, blurring due to imbalanced thickness may occur.

In this study, we investigated effect of a selfregularized GAN based Frozen-to-FFPE algorithm by a prospective reader study.

METHOD

In this study we included 30 frozen and 30 ffpe sections from 30 lung adenocarcinoma and squamous cell carcinoma patients collected from 2 different institutions. All samples scanned with Leica Aperio AT2 WSI scanner and de-identified before transformation and reader studies. With Al-Generated WSIs, 90 WSIs included to reader study.

The Generative Adversarial Network (GAN) based algorithm consists of a generator and a discriminator parts. To preserve nuclear and fine details, a selfregularization and spatialattention mechanism also developed.

12 pathologists from two different institutions attended to reader study. 30 questions were asked to participants with corresponding Whole-Slide images on a web-based WSI viewer and questionnaire software named ViraTest, developed by Virasoft **Corporation.**

The questionnaire consisted of the diagnosis, the image quality, presence of artifacts for single image questions, and the change in quality and artifacts for double-side-view image questions (FS, and AI-FS side by side). The time spent in each question was also recorded.

	6/120											
Tanınız	Nedir?	G	iörüntü kalite	esi Artefak	t yok Katla	anma Artefaktı?	Kalın Kesit Artefaktı?	Soluk Boya Artefak	tı? Donma Artefak	tı? Diğer Artefaktl	ar? 01:54:32	
a 6 Seçini	Z	~	Seçiniz	•							PREVIOUS	NRAKI Save & Quit
							Frozen Ke	sit				
	10 mm							2				
		Tanınız Nedir?		Görüntü	Artefakt	Katlanma	Kalın Kesit	Soluk Boya	Donma	Diğer	01:54:32	
				kalitesi	yok	Artefaktı?	Artefaktı?	Artefaktı?	Artefaktı?	Artefaktlar?		
	Vaka	Seçiniz	~	Cocinia M							PREVIOUS SONRA	1
E Home Invit	6 e User	Seçiniz		Seçiniz 🗸							Save & Quit	¢8
Name		Seçiniz		Frozen Lung			ation		Draft 2.0 hours	n Progress Done Cancel	Save & Quit	
						Dur				n Progress Done Cancel	Save & Quit	Home / Frozen Section - Lung Study / Fro Invited List
Name Description		Is it suitable for diagnosis?	Artefakt yok	Frozen Lung	Kalın Kesit Artefaktı?	Dur		Changed? Qua	2.0 hours w Image Time ality Has	n Progress Done Cancel Answered	Save & Quit	Home / Frozen Section - Lung Study / Fro Invited List ed 5/120 pleted 120/120 pleted 120/120 pleted 120/120
Name Description Cases	e User	Is it suitable for diagnosis?	Artefakt yok	Frozen Lung Test Set Katlanma	Kalın Kesit	Dura Note	e	Changed? Qua	2.0 hours w Image Time		Save & Quit Show Full Name Image: Star in the star in t	Home / Frozen Section - Lung Study / Fro Invited List ed 5/120 sleted 120/120 sleted 120/120 sleted 120/120 sleted 120/120 sleted 120/120
Name Description Cases [Frozen Lung] Case - 1 [Frozen Lung]	e User Diagnosis	Is it suitable for diagnosis? Çok Kötü		Frozen Lung Test Set Katlanma Artefaktı?	Kalın Kesit Artefaktı?	Dura Note Soluk Boya Artefaktı?	e Donma Artefaktı? Diğer Artefak	Changed? Qua	2.0 hours w Image Time ality Has anged?	Answered	Save & Quit Show Full Name Image: Sho	Home / Frozen Section - Lung Study / Fro Invited List
Name Description Cases [Frozen Lung] Case - 1 [Frozen Lung] Case - 2 [Frozen Lung]	e User Diagnosis Adenokarsinom	Ls it suitable for diagnosis? Çok Kötü		Frozen Lung Test Set Katlanma Artefaktı?	Kalın Kesit Artefaktı?	Dura Not Soluk Boya Artefaktı?	e Donma Artefaktı? Diğer Artefak	Changed? Qua	2.0 hours wilmage ality Has anged? 00:00:07	Answered	Save & Quit	Home / Frozen Section - Lung Study / Fro
Name Description Cases [Frozen Lung] Case - 1 [Frozen Lung] Case - 2 [Frozen Lung] Case - 3 [Frozen Lung] Case - 3 [Frozen Lung]	e User Diagnosis Adenokarsinom Adenokarsinom	Is it suitable for diagnosis? Çok Kötü Çok Kötü		Frozen Lung Test Set Katlanma Artefaktı?	Kalın Kesit Artefaktı?	Soluk Boya Artefaktı?	e Donma Artefaktı? Diğer Artefak 	Changed? Qua	2.0 hours w Image ality Has anged? 00:00:07 00:00:05	Answered	Save & Quit Show Full Name Image: Sho	Home / Frozen Section - Lung Study / Fro
Name Description Cases [Frozen Lung] Case - 1 [Frozen Lung] Case - 2 [Frozen Lung] Case - 3 [Frozen Lung] Case - 4 [Frozen Lung]	e User Diagnosis Adenokarsinom Adenokarsinom	Is it suitable for Gok Kötü Çok Kötü Çok Kötü		Frozen Lung Test Set	Kalın Kesit Artefaktı?	Soluk Boya Artefaktı?	e Donma Artefaktı? Diğer Artefak 	Changed? Qua	2.0 hours 2.0 hours Time ality Has anged? 00:00:07 00:00:07 00:00:07	Answered	Save & Quit Save & Save Save & Save Save & Star Star Star Star Star Star Star Star Star	Home / Frozen Section - Lung Study / Fro Invited List
Name Description Cases [Frozen Lung] Case - 1 [Frozen Lung] Case - 2 [Frozen Lung] Case - 3 [Frozen Lung] Case - 3	e User Diagnosis Adenokarsinom Adenokarsinom Adenokarsinom	I I I		Frozen Lung Test Set	Kalın Kesit Artefaktı?	Soluk Boya Artefaktı?	e Donma Artefaktı? Diğer Artefak Donma Artefaktı? Diğer Artefak Diğer Artefak Diğer Artefak Diğer Artefak Diğer Artefak Diğer Artefak Diğer Artefak	Changed? Qua	2.0 hours 2.0 hours 2.0 hours 00:00:07 00:00:05 00:00:07 00:00:06	Answered	Save & Quit Show Full Name Image: Sho	Home / Frozen Section - Lung Study / Fro
Name Description Cases [Frozen Lung] Case - 1 [Frozen Lung] Case - 2 [Frozen Lung] Case - 3 [Frozen Lung] Case - 4 [Frozen Lung] Case - 4	e User Diagnosis Adenokarsinom Adenokarsinom Adenokarsinom	Is it suitable for diagnosis? Çok Kötü Çok Kötü Çok Kötü Çok Kötü		Frozen Lung Test Set	Kalın Kesit Artefaktı?	Soluk Boya Artefaktı?	e Donma Artefakti Diğer Artefak Oon Oon Oon Oon Oon Oon Oon Oon Oon Oon	Changed? Qua	2.0 hours 2.0 hours 2.0 hours 2.0 hours 2.0 hours 2.0 hours 00:00:07 00:00:05 00:00:05 00:00:05 00:00:05	Answered	Save & Quit Show Full Name Image: Sho	Home / Frozen Section - Lung Study / Fro
Name Description Cases [Frozen Lung] Case - 1 [Frozen Lung] Case - 2 [Frozen Lung] Case - 3 [Frozen Lung] Case - 4 [Frozen Lung] Case - 5 [Frozen Lung] Case - 5	e User Diagnosis Adenokarsinom Adenokarsinom Adenokarsinom Adenokarsinom	Is it suitable for diagnosis? Çok Kötü Çok Kötü Çok Kötü Çok Kötü Çok Kötü Çok Kötü		Frozen Lung Test Set	Kalın Kesit Artefaktı?	Soluk Boya Artefaktı?	e Donma Artefaktı? Diğer Artefak Oon Constant Constant Constant Constant	Changed? Qua	2.0 hours 2.0 hours w Image ality Has anged? 00:00:07 00:00:05 00:00:06 00:00:05 00:00:05 00:00:05	Answered	Save & Quit Show Full Name Image: Sho	Home / Frozen Section - Lung Study / Fro
Name Description Cases (Frozen Lung) Case - 1 (Frozen Lung) Case - 3 (Frozen Lung) Case - 3 (Frozen Lung) Case - 5 (Frozen Lung) Case - 5 (Frozen Lung) Case - 5 (Frozen Lung) Case - 7 (Frozen Lung) Case - 7	e User Diagnosis Adenokarsinom Adenokarsinom Adenokarsinom Adenokarsinom Adenokarsinom	Is it suitable for Gok Kötü Çok Kötü Çok Kötü Çok Kötü Çok Kötü Çok Kötü Çok Kötü		Frozen Lung Test Set	Kalın Kesit Artefaktı?	Soluk Boya Artefakti?	Donma Artefakti; Diğer Artefakti; Donma Artefakti; Diğer Artefakti; I I	Changed? Qua	2.0 hours 2.0 hours 2.0 hours 7 ime 00:00:07 00:00:05 00:00:05 00:00:05 00:00:07 00:00:07 00:00:07 00:00:07 00:00:07	Answered	Save & Quit Show Full Name Image: Sho	Home / Frozen Section - Lung Study / Fro
Name Description Cases Cases (Frozen Lung) Case - 1 (Frozen Lung) Case - 2 (Frozen Lung) Case - 3 (Frozen Lung) Case - 4 (Frozen Lung) Case - 5 (Frozen Lung) Case - 6 (Frozen Lung) Case - 7 (Frozen Lung) Case - 8 (Frozen Lung) Case - 8 (Frozen Lung) Case - 8	e User Diagnosis Adenokarsinom Adenokarsinom Adenokarsinom Adenokarsinom Adenokarsinom Adenokarsinom Adenokarsinom	Is it suitable for diagnosis? Çok Kötü		Frozen Lung Test Set	Kalın Kesit Artefaktı?	Soluk Boya Artefakti? 	Donma Artefakt: Diger Artefakti Donma (Artefakti) Diger (Artefakti) Image: I	Changed? Qua	2.0 hours 2.0 hours 2.0 hours 7 ime 00:00:07 00:00:05 00:00:05 00:00:07 00:00:06 00:00:07 00:00:06 00:00:07 00:00:07 00:00:07 00:00:07 00:00:07 00:00:07	Answered	Save & Quit Show Full Name Image: Sho	Home / Frozen Section - Lung Study / Fro
Name Description Cases [Frozen Lung] Case - 1 [Frozen Lung] Case - 2 [Frozen Lung] Case - 3 [Frozen Lung] Case - 4 [Frozen Lung] Case - 5 [Frozen Lung] Case - 6 [Frozen Lung] Case - 7 [Frozen Lung] Case - 7	e User Diagnosis Adenokarsinom Adenokarsinom Adenokarsinom Adenokarsinom Adenokarsinom	Isit suitable for diagnosis? Çok Kötü		Frozen Lung Test Set	Kalın Kesit Artefaktı?	Soluk Boya Artefakti?	Donma Artefakti; Diğer Artefakti; Donma Artefakti; Diğer Artefakti; I I	Changed? Qua	2.0 hours 2.0 hours 2.0 hours 7 ime 00:00:07 00:00:05 00:00:05 00:00:05 00:00:07 00:00:07 00:00:07 00:00:07 00:00:07	Answered	Save & Quit Show Full Name Image: Start Start Image: Start	Home / Frozen Section - Lung Study / Fro

Artificial Intelligence Based Improvement of Pulmonary Frozen Section WSI's, a Pilot Study



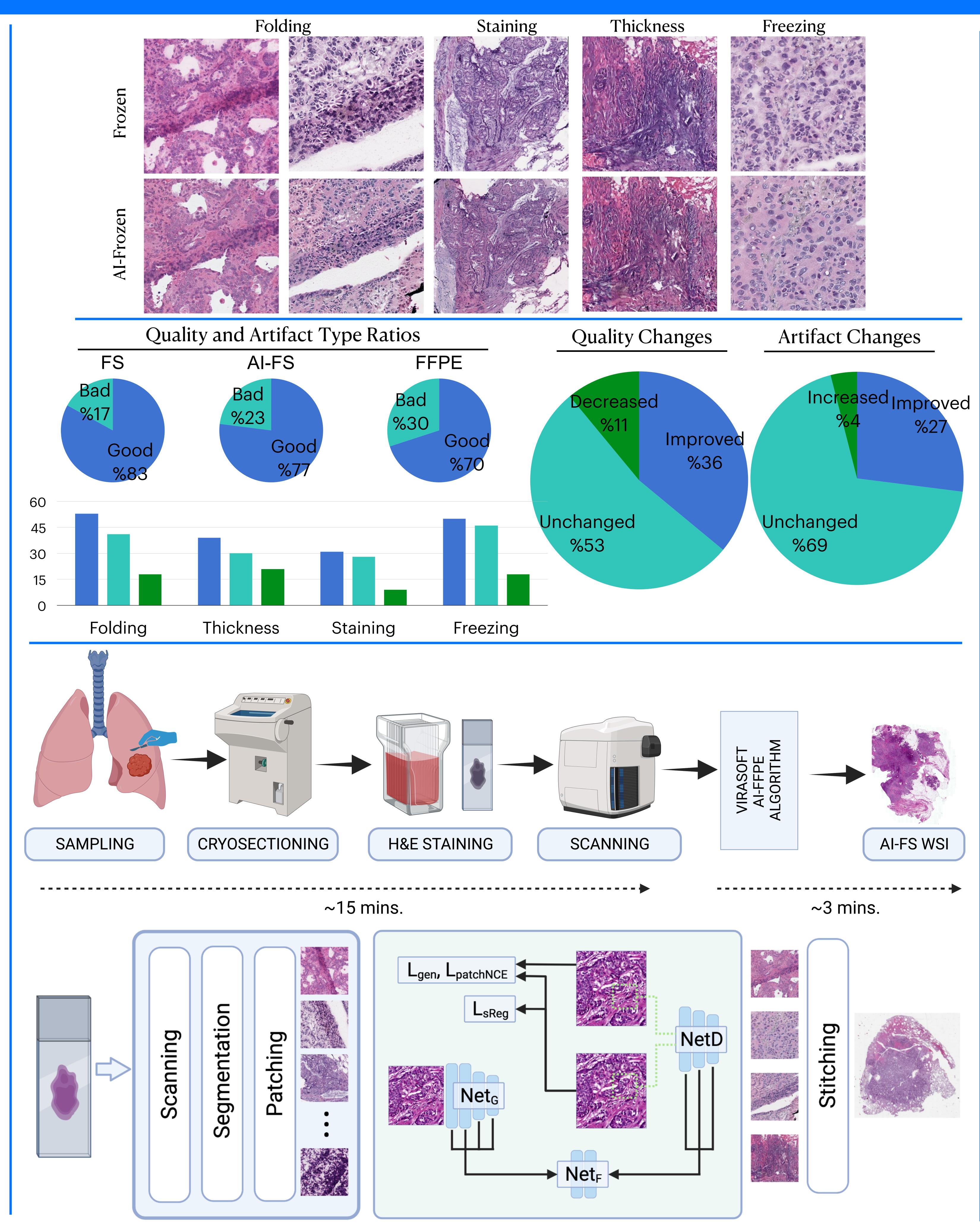

RESULTS

The image quality was measured on a 1 to 5 scale, from worst to best image quality. The percent of above average image quality (good and best) for FS, and AI-FS were 17% and 23% (p=0.005).

The percentage of WSI's with folding artifacts were 53%, 41%, and 18% for FS, AI-FS, and FFPE, respectively (FS vs AI-FS, p=0.001). The percentage of WSI's with thickness artifacts were 39%, 30% and 21% for FS,AI-FS, and FFPE (FS vs AI-FS, p=0.25). The percentage of WSI's with staining defects were 31%, 28%, and 9% for FS,AI-FS, and FFPE (FS vs AI-FS, p=0.25). Freezing artifacts were seen in 50%, 46%, and 18% of FS, AI-FS, and FFPE WSI's (FS vs AI-FS, p=0.29).

Side by side evaluation of FS and AI-FS revealed that the image quality was improved in 36%, unchanged in 53%, and decreased in 11% in AI-FS, whereas artifacts were improved in 27%, unchanged in 69%, and increased in 4%, respectively.

	FS (%)	AI-FS (%)	FFPE (%)
Above Average Quality	17	23	70
Folding Artifacts	53	41	18
Thickness Artifacts	39	30	21
Stain Defects	31	28	9
Freezing Artifacts	50	46	18
Other Artifacts	31	23	8

CONCLUSION

Virasoft AI-FFPE algorithm increased image quality, decreased some of the artifacts of frozen section in lung cancer WSI's. Overall quality of FS WSI's were improved with the algorithm. In the further studies, our team will investigate effect of the algoritm on data from different scanners and tissues to understand generalizability of the algorithm.

REFERENCE

A deep-learning model for transforming the style of tissue images from cryosectioned to formalin-fixed and paraffin-embedded. Ozyoruk KB, Can S, Darbaz B, Başak K, Demir D, Gokceler GI, Serin G, Hacisalihoglu UP, Kurtuluş E, Lu MY, Chen TY, Williamson DFK, Yılmaz F, Mahmood F, Turan M. Nature Biomedical Engineering 6: 1407–1419, 2022